G.M. Pellegrini¹, D. Pigliapoco^{1,2}, E. Pisello^{3,4}, M. Ciuffreda³, A. Grilli⁵, J. Silvestri⁴, L. Brugiaferri⁴, I. Ponzio⁶, A. Gigante⁷, L. Memè⁸, D. Galante⁹.

¹ Clinical Department of Orthopaedic Surgery, Università Politecnica delle Marche, Ancona, Italy.

² Department of Orthopaedic Surgery, AST Ancona, Fabriano, Italy

³ Department of Anesthesia, Resuscitation, Intensive Care, and Pain Management Unit, AST Ancona, Fabriano, Italy.

⁴ Department of Anesthesia, Resuscitation, Intensive Care, and Pain Management, Università Politecnica delle Marche, Ancona Italy.

⁵General Surgery Resident, Université Libre de Bruxelles, Belgium.

⁶ Department of Orthopaedic Surgery, AST Pesaro Urbino, Azienda Ospedaliera Ospedali Riuniti Marche Nord, Italy.

⁷ Head, Clinical Department of Orthopaedic Surgery, Università Politecnica delle Marche, Ancona, Italy.

⁸ Head, Department of Orthopaedic Surgery, AST Pesaro Urbino, Azienda Ospedaliera Ospedali Riuniti Marche Nord, Italy.

⁹ Head, Department of Anesthesia, Resuscitation, Intensive Care, and Pain Management Unit, Cerignola, Italy.

Corresponding author: M. Ciuffreda, Department of Anesthesia, Resuscitation, Intensive Care, and Pain Management Unit AST Ancona Fabriano Italy. Email: ciuffredamat@libero.it

Key points

This case report presents diagnosis, anesthesiological management and surgical treatment of an acromial isolated fracture, a rare condition commonly associated with other injuries of the shoulder as fracture of glenoid process, scapula or clavicle and disruption of superior shoulder suspensory complex.

Abstract

An isolated posterolateral acromion fracture was diagnosed in a 55 years old amateur cyclist after a fall on the shoulder. Diagnosis was made by clinical examination and was confirmed by x-ray and computerized tomography. The fracture was treated with open reduction and fixation with two cannulated screws and tension band under locoregional anesthesia, using a combination between ultrasound guided and ENS assisted supraclavicular brachial plexus block and suprascapular nerve block in anterior approach. Fracture healing was completed without symptoms or functional limitations. Six months after surgery patient had completely returned to his preinjury sport activities.

Keyword

acromial isolated fracture, direct fall on the shoulder, suprascapular block anterior approach, brachial plexus supraclavicular block.

Introduction

Isolated fractures of the acromion process are rare. They represent 8-10 % of all fractures of the scapula, wich represent 1% of all fractures^{1,2}. This fracture is commonly associated with other injuries of the shoulder as fracture of glenoid process, scapula or clavicle and disruption of superior shoulder suspensory complex². The most frequent mechanism of injury is a direct fall on the shoulder; early diagnosis has a crucial importance in order to decide the proper treatment and avoid complications. Diagnosis is made by clinical examination and x-ray exams based on anteroposterior projections and, in some cases, axillary and scapular "Y" views1. Computerized tomography allows a more accurate study of the fracture and facilitating its classification and subsequent treatment³. We aim to present a case report on a posterolateral acromion isolated fracture and its perioperative management.

Pellegrini et al. Perioperative management in acromion fracture

UAJ

Case report

A 58-years-old male amateur cyclist sustained a right shoulder injury after a direct fall on it.

He went to the emergency room few days after the trauma presenting to our attention with pain during active and passive movements, no pain during acupression of the acromion, functional impotence, edema and right shoulder ecchymosis.

Clinical examination showed normal neurological assessment. During shoulder inspection and palpation, a deformation with over morphological crepitius posterolateral angle of the acromion was pointed out. Anteroposterior and lateral radiographic views of right shoulder showed a displaced fracture of the posterolateral angle of the acromion with a reduction of the subacromial space; no associated injuries were found. 3D reconstructed computer tomography provided more details on fracture allowing an optimal classification. Fracture was classified as a Khun stage III (because of the inferiorly displaced fragment and the reduction in the subacromial space) and Ogawa type I (fracture interested the anatomic acromion) (Figure 1 and 2).

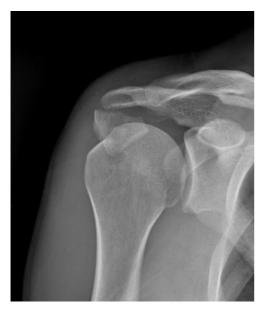

Figure 1.: Preoperative anteroposterior x-ray image.

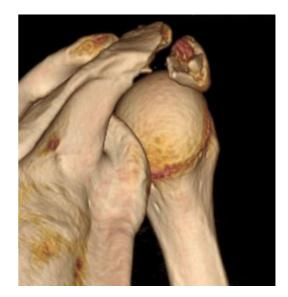

Figure 2.: Preoperative 3D reconstructed CT scan.

Patient was informed about his clinical condition and necessity for surgical intervention; he also underwent anesthesiological evaluation while being informed about chosen anesthesiological approach for surgery.

Following monitoring of vital parameters (NIBP, pulse oximetry, ECG, body temperature using a spot-on sensor) and sedation with Midazolam IV 0.03 mg/kg, targeted regional anesthesia was performed. Due to history of cervical pain, a combination of right sided ultrasound guided and ENS assisted supraclavicular brachial plexus block and suprascapular nerve block in anterior approach (single entry point for two blocks) was chosen (*Figure 3*); Ropivacaine 3 mg/kg for a total of 30 ml (25 ml supraclavicular block, 5 ml suprascapular block) was used, waiting for an onset time of at least 30 minutes.

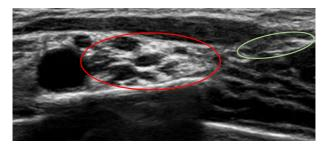

Figure 3.: A combination of ultrasound guided and ENS assisted supraclavicular brachial plexus block (red circle) and suprascapular nerve block in anterior approach (green circle). Best combination to get a single entry point for two blocks.

Surgical management consisted of a posterior surgical approach through right deltoid muscle with a 6 cm long incision placed directly over the posterolateral angle of the acromion (*Figure 4*).

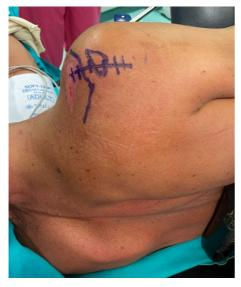

Figure 4. Surgical approach through deltoid muscle.

Open reduction and osteosynthesis were achieved using two 4,00 mm cannulated screws and a cerclage based on $n^{\circ}1$ FiberTak anchor and high strength wire (*Figure 5 and 6*). Under fluoroscopic guide, fixation was found to be stable.

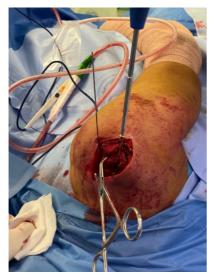

Figure 5.: Osteosynthesis with two cannulated screws.

Postoperative period was uneventful. Patient was hospitalized for two days and his right shoulder was sling-immobilized for 4 weeks. Patient returned for the first radiographic control after 1 month; radiographs was found to be acceptable with a good bone consolidation and a normal subacromial space. Patient was then allowed to start active and passive exercises under the supervision of a physiotherapist. Subsequent clinical and radiographic controls carried out at 4 and 6 months after surgery showed a remarkably stable fracture, without displacement and a noticeable improvement in physical performances (*Figure 6*).

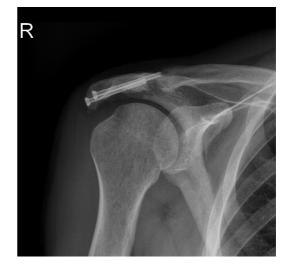

Figure 6. Radiographic control at 6 months

3 months after surgery patient restarted cycling and swimming without symptoms. He reported just a mild supraspinatus fatigue after heavy cycling. Functional outcome was also evaluated at 6 months applying the Costant Murley Score. He totalized 98 points, reporting just a slight limitation in abduction, with a range of motion between 121 and 150 degrees. Patient was completely satisfied with an excellent quality of life and no limitation during sport activities and daily work.

Discussion

Scapula is a triangular bone articulated with distal clavicle and humeral head where numerous tendons and ligaments insert⁴. Acromion is the most lateral bony projection of the scapula, forming the outer angle of the shoulder⁵. Acromion fractures are a quite rare event. They represent 8-10 % of all fractures of the scapula, wich represent 1% of all fractures^{1,2}. This fracture is commonly associated with other injuries of the shoulder

as glenoid process, scapula or clavicle fractures and superior shoulder suspensory complex distruption². The most common mechanism causing these fractures is a massive and direct force often found in high speed accidents, motor vehicle collision or cycling fall^{3,6,7}. Other rare causes recently described are overuse injuries, stress fractures and shoulder arthroplasty, all related to tension applied on the acromion by deltoid muscle^{2,8,9,10}. There are two main classifications for acromion fractures described in literature: Ogawa Khun's and classifications. Ogawa classifies fractures in two types according to their localization: type I fractures interest acromion and extremely lateral spine; type II fractures are located in more medial spine¹¹. Khun classifies acromion fractures in three types according to their displacement: type I fractures are minimally displaced and they could be avulsion fractures with no direct trauma (type IA) or traumatic fractures (type IB); type II fractures are displaced without causing a reduction of the subacromial space; type III fractures are displaced inferiorly and cause a reduction of the subacromial space causing impingement. Khun et al. recommend open reduction and internal fixation only in fractures associated with subacromial space reduction¹.

Studies report good clinical outcomes in non-displaced or minimally displaced fractures sling treated conservatively. However, displaced fractures complicate if not surgically treated¹³. Complications associated with nonoperative treatment of displaced acromial fractures are painful stiff shoulder, symptomatic nonunion, rotator cuff tears, subacromial impingement and activity limitation, humeral head subluxation and brachial plexus injury. Therefore, early surgery should be considered for the displaced fractures^{12,13,14}.

Hill et al. recommend surgical treatment in event of complications or displacement >1 cm upon radiographic evaluation¹⁵. Early surgical treatment allows a complete return to pre-injury activities. On the other hand, more than 50% of patients treated belatedly will have significant functional limitations²¹. Various fixation

techniques exist, including K-wire fixation, tension band wiring, screw fixation, plate fixation or arthroscopic treatment. Unfortunately, various studies in literature have analyzed a small number of patients not sufficient to evaluate the real efficiency of each technique^{13,15,16,17}. Osteosynthesis with k-wires is considered by many an inadequate treatment, because unable to accomplish an adequate fracture compression not allowing a stable fixation, as described by Bauer et al. who reported implant failure^{6,13,18}. Plate fixation is also not endorsed by all authors. For distal acromion fractures conventional plate fixation may not be optimal due to thin nature of the bone causing possible malunion and impingement. Plate osteosynthesis could also lead to infection and irritation¹⁸. A tension band technique should be considered to permit rotational control of the distal fragment and compression at fracture site^{15,18,19}. Cannulated screws are less invasive, their removal is not necessary and they allow for an excellent clinical outcome²⁰. Fixation with screws is a good solution in case of lateral and non-comminuted fracture².

Based on literature evidences our patient was treated with two cannulated screws and a tension band using a FiberTak anchor and high strength wire, in order to reach rotational control and a more stable compression.

A combination of ultrasound guided and ENS assisted supraclavicular brachial plexus block and suprascapular nerve block in anterior approach allowed us to get an effective and complete block for shoulder surgery using a single needle entry point while avoiding common interscalene block risks and complications.

Conclusion

Isolated acromion fractures are a rare entity. They are commonly treated conservatively, but the patient must be treated with osteosynthesis if the displacement is > 1 cm or there are complications as painful stiff shoulder, symptomatic nonunion, rotator cuff tears, subacromial impingement or associated fractures. In order to reach the best results in terms of reduction, compression, stability and hardware tolerance, cannulated screws and tension band can be an excellent surgical solution.

A combination of ultrasound guided and ENS assisted supraclavicular brachial plexus block and suprascapular nerve block in anterior approach allows to get an effective and complete block for shoulder surgery using a single needle entry point while avoiding common interscalene block risks and complications.

References

1) Kuhn JE, Blasier RB, Carpenter JE. Fractures of the acromion process: a proposed classification system. J Orthop Trauma. 1994;8(1):6-13. doi: 10.1097/00005131-199402000-00002. PMID: 8169698.

2) Çiçekli Ö, Akar A, Topçu HN. Displaced acromion fracture: A rare injury, case report. Int J Surg Case Rep. 2017;39:313-316. doi: 10.1016/j.ijscr.2017.08.051. Epub 2017 Sep 1. PMID: 28898793; PMCID: PMC5602832.

 Dukan R, Abboud J, Ouchrif Y. Isolated Acromial Fracture in a Cyclist: A Case Report and Review of the Literature. JBJS Case Connect. 2020 Jul-Sep;10(3):e2000079. doi: 10.2106/JBJS.CC.20.00079.
 PMID: 32910576.

4) von Schroeder HP, Kuiper SD, Botte MJ. Osseous anatomy of the scapula. Clin Orthop Relat Res. 2001 Feb;(383):131-9. doi: 10.1097/00003086-200102000-00015. PMID: 11210947.

5) Stoots SJM, Derksen RJ. The Floating Acromion: A Rare and Previously Unreported Injury Possibly Requiring Surgical Stabilization. Case Rep Orthop. 2020 Jul 15;2020:9465370. doi: 10.1155/2020/9465370. PMID: 32733731; PMCID: PMC7378587.

 Bauer G, Fleischmann W, Dussler E. Displaced scapular fractures: indication and long-term results of open reduction and internal fixation. Arch Orthop Trauma Surg. 1995;114(4):215-9. doi: 10.1007/BF00444266. PMID: 7662477. 7) Brandsema B, Neuhaus V, Gradl G, Ring DC. Extraarticular scapular fractures: comparison of theoretical and actual treatment. Shoulder Elbow. 2016 Jan;8(1):3-8. doi: 10.1177/1758573215578587. Epub 2015 Mar 22. PMID: 27582994; PMCID: PMC4935171.

8) Hall RJ, Calvert PT. Stress fracture of the acromion: an unusual mechanism and review of the literature. J Bone Joint Surg Br. 1995 Jan;77(1):153-4. PMID: 7822376.

9) Patterson DC, Chi D, Parsons BO, Cagle PJ Jr. Acromial spine fracture after reverse total shoulder arthroplasty: a systematic review. J Shoulder Elbow Surg. 2019 Apr;28(4):792-801. doi: 10.1016/j.jse.2018.08.033. Epub 2018 Nov 26. PMID: 30497925.

10) Levy JC, Blum S. Postoperative acromion base fracture resulting in subsequent instability of reverse shoulder replacement. J Shoulder Elbow Surg. 2012 Apr;21(4):e14-8. doi: 10.1016/j.jse.2011.09.018. Epub 2011 Dec 21. PMID: 22192769.

11) Ogawa K, Naniwa T. Fractures of the acromion and the lateral scapular spine. J Shoulder Elbow Surg. 1997 Nov-Dec;6(6):544-8. doi: 10.1016/s1058-2746(97)90087-2. PMID: 9437604.

12) Zhang W, Sun Z, Li W, Yan J, Han L, Han S, Yang X, Zhao B. The study of screw placement parameters for Ogawa type I acromial fractures by 3D simulation. J Orthop Surg Res. 2021 Apr 14;16(1):257. doi: 10.1186/s13018-021-02416-3. PMID: 33853640; PMCID: PMC8045168.

13) Hess F, Zettl R, Welter J, Smolen D, Knoth C. The traumatic acromion fracture: review of the literature, clinical examples and proposal of a treatment algorithm. Arch Orthop Trauma Surg. 2019 May;139(5):651-658. doi: 10.1007/s00402-019-03126-6. Epub 2019 Jan 22. PMID: 30671623.

14) Bhaduri I, Thakur R, Kumar S, Rajak MK. IsolatedFracture of the Acromion Process: A Case Report.Cureus. 2021 Mar 22;13(3):e14032. doi:

10.7759/cureus.14032. PMID: 33767940; PMCID: PMC7982874.

15) Goss TP. The scapula: coracoid, acromial, and avulsion fractures. Am J Orthop (Belle Mead NJ). 1996 Feb;25(2):106-15. PMID: 8640380.

16) Mick CA, Weiland AJ. Pseudoarthrosis of a fracture of the acromion. J Trauma. 1983 Mar;23(3):248-9. doi: 10.1097/00005373-198303000-00014. PMID: 6834449.

17) Russo R, Vernaglia Lombardi L, Giudice G, Ciccarelli M. Arthroscopic treatment of isolated fracture of the posterolateral angle of the acromion. Arthroscopy.
2007 Jul;23(7):798.e1-3. doi:

10.1016/j.arthro.2006.03.007. Epub 2006 Nov 22. PMID: 17637424.

18) Hill BW, Anavian J, Jacobson AR, Cole PA. Surgical management of isolated acromion fractures: technical tricks and clinical experience. J Orthop Trauma. 2014 May;28(5):e107-13.

10.1097/BOT.000000000000040. PMID: 24270357.

19) Anavian J, Wijdicks CA, Schroder LK, Vang S, Cole
PA. Surgery for scapula process fractures: good outcome
in 26 patients. Acta Orthop. 2009 Jun;80(3):344-50. doi:
10.3109/17453670903025394. PMID: 19857183;
PMCID: PMC2823212.

20) Alawad MO, Alharthi S, Mahmoud J, Alanazi B, Surur S. Open Fracture of the Acromion: An Isolated Injury with Oblique-Type Fracture. Case Rep Orthop. 2018 Jun 10;2018:2107059. doi: 10.1155/2018/2107059. PMID: 29984020; PMCID: PMC6015693.

21) Kim DS, Yoon YS, Kang DH. Comparison of early fixation and delayed reconstruction after displacement in previously nondisplaced acromion fractures.
Orthopedics. 2010 Jun 9;33(6):392. doi: 10.3928/01477447-20100429-11. PMID: 20806772.